

## A case of an obstructive intramural haematoma during percutaneous coronary intervention successfully treated with intima microfenestrations utilising a cutting balloon inflation technique

Article (Published Version)

Alsanjari, Osama, Myat, Aung, Cockburn, James, Karamasis, Grigoris V, Hildick-Smith, David and Kalogeropoulos, Andreas S (2019) A case of an obstructive intramural haematoma during percutaneous coronary intervention successfully treated with intima microfenestrations utilising a cutting balloon inflation technique. *Case Reports in Cardiology*, 487504. pp. 1-5. ISSN 2090-6404

This version is available from Sussex Research Online: <http://sro.sussex.ac.uk/id/eprint/84038/>

This document is made available in accordance with publisher policies and may differ from the published version or from the version of record. If you wish to cite this item you are advised to consult the publisher's version. Please see the URL above for details on accessing the published version.

### **Copyright and reuse:**

Sussex Research Online is a digital repository of the research output of the University.

Copyright and all moral rights to the version of the paper presented here belong to the individual author(s) and/or other copyright owners. To the extent reasonable and practicable, the material made available in SRO has been checked for eligibility before being made available.

Copies of full text items generally can be reproduced, displayed or performed and given to third parties in any format or medium for personal research or study, educational, or not-for-profit purposes without prior permission or charge, provided that the authors, title and full bibliographic details are credited, a hyperlink and/or URL is given for the original metadata page and the content is not changed in any way.

## Case Report

# A Case of an Obstructive Intramural Haematoma during Percutaneous Coronary Intervention Successfully Treated with Intima Microfenestrations Utilising a Cutting Balloon Inflation Technique

Osama Alsanjari,<sup>1</sup> Aung Myat,<sup>1</sup> James Cockburn,<sup>1</sup> Grigoris V. Karamasis <sup>2</sup>,  
David Hildick-Smith,<sup>1</sup> and Andreas S. Kalogeropoulos <sup>1</sup>

<sup>1</sup>Department of Cardiology, Royal Sussex County Hospital, Brighton and Sussex University Hospitals NHS Trust, Brighton, UK

<sup>2</sup>Department of Cardiology, The Essex Cardiothoracic Centre, Basildon, UK

Correspondence should be addressed to Andreas S. Kalogeropoulos; [andkalog@gmail.com](mailto:andkalog@gmail.com)

Received 12 August 2018; Revised 29 September 2018; Accepted 24 October 2018; Published 19 November 2018

Academic Editor: Kuan-Rau Chiou

Copyright © 2018 Osama Alsanjari et al. This is an open access article distributed under the Creative Commons Attribution License, which permits unrestricted use, distribution, and reproduction in any medium, provided the original work is properly cited.

During percutaneous coronary interventions (PCI), good lesion preparation with adequate balloon predilatation is a fundamental step before stent deployment in order to achieve optimal stent expansion and favourable long-term outcomes post PCI. During PCI, inadvertent vessel tearing can occur, resulting in coronary dissections and formation of intramural haematomas. The latter might be associated with compression of the vessel lumen and significant compromise of the coronary blood flow leading to myocardial ischaemia and infarction. Herein, we present a case of intramural haematoma that occurred after PCI of the left anterior descending artery resulting in occlusion of the vessel and the subsequent use of a cutting balloon inflation technique to resolve the haematoma and restore the normal coronary blood flow.

## 1. Introduction

Appropriate lumen enlargement with balloon predilatation is an essential part of successful stent deployment and adequate expansion during percutaneous coronary interventions (PCI) [1, 2]. Plaque fracture with dissection of the arterial wall after balloon predilatation is considered a key component of this process. However, during subsequent stent deployment, inadvertent vessel tearing may also occur at the transition point between the rigid stent struts and the adjacent arterial wall [3]. This injury can have various manifestations from innocuous small edge dissections to intramural haematomas. The latter form is defined as blood accumulation in the medial space with displacement of the internal elastic membrane inward and the external elastic membrane outward with or without identifiable entry or exit point [4]. Post-PCI intramural haematomas can cause

extensive compression of the true lumen of the vessel, resulting in myocardial ischaemia and myocardial infarction [5]. Bailout treatment of intramural haematomas through further stenting, reentry with a stiff chronic total occlusion- (CTO-) dedicated guidewire, or microfenestrations with cutting or scoring balloons has been previously described [6–12]. However, there is still no consensus regarding the optimal treatment strategy. Herein, we present a case of a flow-limiting intramural coronary haematoma following PCI that was successfully treated with microfenestrations of the intima layer, utilising a cutting balloon inflation technique.

## 2. Case Report

A 70-year-old man transferred to our institution with a 24-hour history of intermittent central chest pain and evidence of inferior ST elevation myocardial infarction (STEMI) on

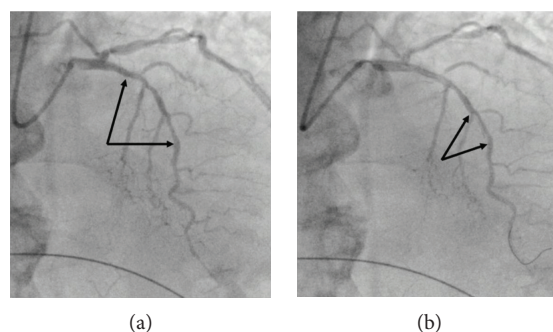

FIGURE 1: (a) Long segment of moderate to severe stenosis in the LAD. Arrows indicate the target segments for deployment of the stents. (b) Intima flap, following lesion predilatation (arrows).

the twelve-lead electrocardiogram. He was an ex-smoker with a history of 10 pack-years without any significant past medical history and not on any regular medications.

Given his symptoms and the associated ECG findings, he was transferred to the catheterisation laboratory and an emergency coronary angiography was performed via the right radial artery access route using a 6Fr arterial sheath. The left main (LMS) and the right coronary artery (RCA) were engaged with a 5f Judkins left (JL) 3.5 diagnostic catheter and a 6f Judkins right (JR) 4.0 guiding catheter, respectively. The left coronary system revealed a patent LMS, a tubular moderate to severe stenosis extending from the proximal to the mid segment of the left anterior descending artery (LAD) (Figure 1(a)), and a minor nonobstructive atheroma in a nondominant left circumflex artery (LCx). The RCA was acutely occluded. We proceeded to primary PCI of the RCA. Using the 6Fr JR4 guiding catheter, a Sion Blue guide wire (Asahi INTECC Co., Ltd.) was passed through the occluded segment into the distal vessel. Predilatation was then performed with a 2.5 mm Trek, semicompliant, balloon (Abbott Vascular) with immediate restoration of TIMI 3 flow. This revealed a critical mid vessel stenosis, which was subsequently stented with an Orsiro (BIOTRONIK)  $3.5 \times 30$  mm drug eluting stent (DES), deployed at 12 atmospheres and postdilated with a  $3.75 \times 20$  mm Accuforce (Terumo) noncompliant (NC) balloon inflated to 20 atmospheres with an excellent final angiographic result.

In light of the significant bystander disease, we elected to treat the proximal-mid LAD stenosis during the index procedure. Using a 6Fr EBU 3.5 guiding catheter, the lesion was crossed with a Sion Blue guide wire and predilatation was performed with a Trek (Abbott Vascular),  $2.5 \times 20$  mm, semicompliant balloon followed by a  $3.0 \times 20$  mm Accuforce (Terumo) NC balloon at 12 atmospheres. Following predilatation, we could easily identify an intima flap within the stenotic lesion (Figure 1(b)). Aiming to cover the dissection flap, we deployed a  $2.75 \times 26$  mm Orsiro (BIOTRONIK) DES at the mid segment, which was overlapped proximally with a  $3.5 \times 20$  mm Orsiro (BIOTRONIK) DES. The overlapping part of the stents was then postdilated with the 3.5 mm stent balloon at 16 atmospheres. The succeeding cine-acquisition demonstrated a significant luminal stenosis at the outflow of the distal stent (Figure 2(a)), associated with new dynamic anterior ST elevation on the ECG and chest discomfort of the

patient. The administration of two consecutive bolus 300 mcg of intracoronary nitrates failed to resolve stenosis and restore normal blood flow, a finding in keeping more likely with a plausible iatrogenic intramural haematoma rather than a coronary spasm. As the patient was clinically unstable and rapidly deteriorating, we initially opted not to perform further assessment with an intravascular ultrasound (IVUS) and quickly treat the haematoma with an additional stent implantation, but after deploying a  $2.5 \times 18$  mm Orsiro (BIOTRONIK) DES, the subintimal haematoma was propagated more distally with further subtotal occlusion of the vessel (Figure 2(b)). At this stage, we selected to treat the haematoma with a cutting balloon inflation technique, intending to create multiple microfenestrations and relieve the excess inner luminal pressure caused by the haematoma. First, a  $2.5 \times 6$  mm Flextome (Boston Scientific) cutting balloon was successfully delivered at the outflow of the distal stent. Then, we inflated the balloon at nominal pressure, exactly at the transition point between the distal edge of the stent and the adjacent unstented vessel wall (Figure 3(a)). Successive angiography demonstrated complete resolution of the luminal stenosis with complete restoration of TIMI 3 flow (Figure 3(b)). The patient's troponin level from a blood sample taken on admission was 4528.00 ng/L (normal range 0–14 ng/L), and an echocardiogram two days after his index procedure showed preserved left ventricular systolic function with an ejection fraction of 55–60% and regional wall motion abnormalities involving hypokinesia of the basal to mid-inferior and inferolateral wall segments. The rest of the myocardial segments had normal contractility. The patient had further follow-up in the outpatient cardiology clinic 3 months later, where he reported an excellent recovery and denied any recurrent symptoms. Additional follow-up has been scheduled for one year after his successful PCI and myocardial infarction.

### 3. Discussion

Subintimal haematoma is a well-recognised complication after PCI. It is defined as blood accumulation in the medial space with displacement of the internal elastic membrane inward and the external elastic membrane outward with or without distinguishable entry or exit points, and its diagnosis is confirmed with the utilisation of intravascular imaging

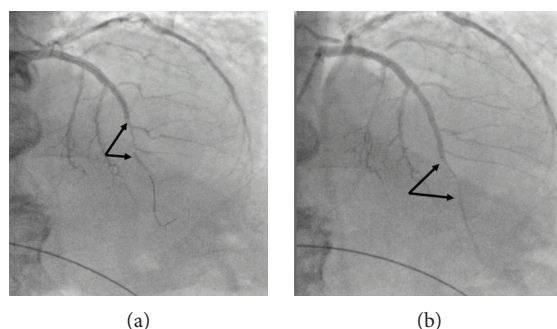

FIGURE 2: (a) Significant luminal stenosis at the level of two small diagonal branches (arrows) after deployment of the stents and postdilatation of the overlapping segment with the 3.5 mm stent balloon at 16 atmospheres. Stenosis did not resolve after intracoronary administration of two consecutive 300 mcg bolus doses of nitrates. (b) Further overlapping stenting resulted in propagation of the haematoma and significant distal luminal stenosis after the level of the two small diagonal branches (arrows).

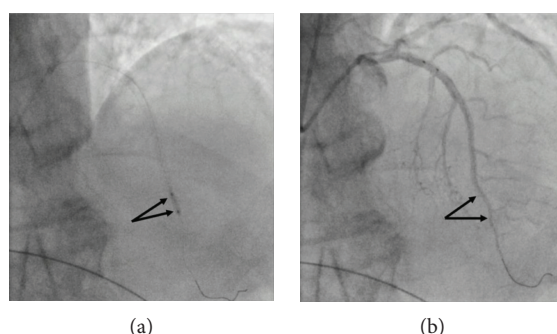

FIGURE 3: (a) Inflation of a 2.5 mm cutting balloon at nominal pressure at the transition of the stent struts to the adjacent unstented reference segment (arrows). (b) Restoration of normal TIMI 3 flow after inflation of cutting balloon at nominal pressure (arrows).

modalities, such as the IVUS and optical coherence tomography (OCT) [4]. A previous observational IVUS study, in an unrestricted cohort of patients including 1025 subjects, demonstrated an overall incidence of 6.7%. Furthermore, 60% of the detected haematomas had an angiographic appearance of an intimal dissection flap, and in 29% of those, no significant angiographic abnormality was identified [5]. The underlying mechanism of dissection and subsequent intramural haematoma is multifaceted. Previous pathological findings indicate that an intramural haematoma begins as a dissection to the media and propagates along the medial plane into more normal arterial segments but does not reenter the lumen. After stent implantation, the dissection usually occurs at the edge of the stent, at the transition point between the rigid struts and the nearby unstented reference segment. Once medial dissection occurs, haematoma formation and expansion seem to require a normal arc of arterial wall, whilst a scarred diseased media behind an atherosclerotic plaque area may prevent the propagation of the dissection [5]. A previous observational study of post-PCI edge dissections involving OCT morphometric analysis has shown that a stent landing zone involving an area with significant plaque burden can increase the risk of stent edge dissection by more than 6 times. In addition, circumferential calcium angle, fibrous cap thickness, and vessel overstretching were also independent predictors for the occurrence of edge dissections

[13]. In this study, 10% of the edge dissections were associated with the formation of subintimal haematoma [13].

Although it is a rare PCI complication, intramural haematoma can be associated with a pressure-driven enlargement of the medial space with vessel lumen compression resulting in significant blood flow disturbances and ischaemia. Prompt recognition and immediate treatment in this context are paramount in order to restore the normal coronary blood flow and resolve ischaemia. As it may prove challenging to recognise the haematoma by angiography alone, intravascular imaging with OCT and IVUS can help to delineate the relevant anatomy and confirm the diagnosis [14]. By IVUS, an intramural haematoma appears as a homogeneous, hyperechoic, crescent-shaped area. The echogenicity of the blood depends on the flow rate, red cell aggregation, and fibrin contents [5]. In the OCT, the intramural haematoma appears as a low-signal area with low light attenuation usually located at the level of the media tunica and demarcated externally by the adventitia [13]. However, forceful injection of contrast media that usually encompasses OCT imaging can increase the risk of further expansion of the medial dissection with more distal propagation of the haematoma. In our case, we opted not to perform an IVUS or OCT as the patient was rapidly deteriorated with profound symptoms of chest pain and dynamic ECG changes. In addition, the constellation of angiographic findings and the

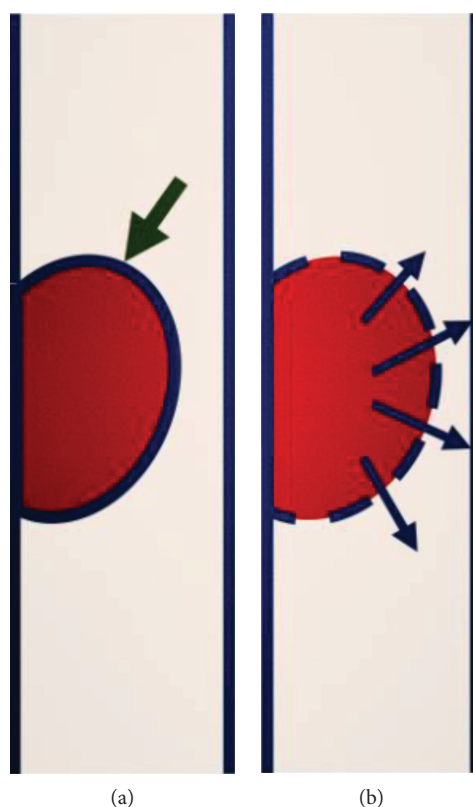

FIGURE 4: (a) Intramural haematoma (green arrow) can cause luminal obstruction, with significant flow disturbances resulting in significant ischaemia and ensuing myocardial infarction. (b) After single cutting balloon inflation at nominal pressure, the balloon blades generate several microfenestrations on the intima surface. The result is the creation of various blood exit points (blue arrows) that relieve the internal haematoma pressure towards the lumen of the vessel and restore normal blood flow.

ineffective administration of intracoronary nitrates were highly suggestive of intramural haematoma diagnosis.

So far, the management of post-PCI intramural haematoma remains controversial and there is no general consensus on optimal therapeutic strategy. Previously published reports have highlighted the role of further stenting, reentry with a stiff CTO guide wire, and also intimal fenestrations with either a cutting or a scoring balloon [6–12]. Treatment with an additional stent embraces an additional risk of further propagating the haematoma more distally, as this was evidently shown in our case. In addition, the use of a stiff guide wire might prove difficult as the manipulation of the wire usually requires expert skills and might also be time consuming. In our case, we applied an elegant and practical technique to treat the haematoma involving the creation of intima microfenestrations by using a cutting balloon. We chose a balloon-artery size ratio of 1 : 1 and specifically aimed to inflate the balloon at the site of the distal edge of the stent and only on nominal pressure to minimise the extent and degree of arterial wall injury. The rationale of this technique is that the blades of the balloon would easily create microfenestrations and reentry points at the intima that will eventually allow the intramural blood to exit and induce decompression of the medial space with successive resolution of the luminal stenosis (Figure 4). In addition, minimal vessel trauma will ensure smooth healing of the vessel wall without the need for further stent deployment and increased odds for

optimal long-term outcomes without major adverse coronary events. In a previous case report of a spontaneous left main coronary artery dissection, treatment with stents resulted in propagation of the intramural haematoma with subsequent compromise of coronary blood flow that was successfully dealt with a cutting balloon inflation, subsequent resolution of the haematoma, and restoration of coronary blood flow. The patient had an excellent recovery and remained asymptomatic at one-year follow-up [12]. Similarly, in two cases with a CTO, PCI using an antegrade and retrograde dissection and reentry technique stent deployment resulted in a compressive intramural haematoma associated with coronary flow compromise. In both occasions, the haematomas were resolved with a cutting balloon inflation and the patients remained asymptomatic without any adverse events at one-year follow-up [11]. In another report, where a balloon predilatation resulted in extensive vessel dissection, a compressive blood flow-limiting haematoma ensued stent deployment. This was successfully treated with a scoring balloon inflation and reinstatement of normal coronary blood flow. Cardiac biomarkers remained within normal range at 6 and 12 hours after procedure. In addition, follow-up coronary angiograms at three months and one year demonstrated an occluded false lumen and a normal coronary flow at the distal vessel [8].

In our case, the patient presented with an acute ST elevation myocardial infarction, and therefore, we performed a



single measurement of troponin levels on admission. Even though after inflation and retraction of the cutting balloon the distal vessel lumen diameter appeared slightly smaller compared to the initial angiogram before the PCI, this is an expected finding secondary to distal vasomotion and associated coronary spasm that have been induced by the vessel injury. Moreover, the specific intervention successfully restored a normal TIMI 3 flow and the patient remained completely asymptomatic at three months after his hospital discharge with a plan for further follow-up at one year after his PCI.

#### 4. Conclusion

Intramural haematoma is an uncommon complication of PCI, which can often be associated with detrimental clinical fallouts including profound ischaemia. Prompt recognition and treatment are of paramount importance. The utilisation of a cutting balloon technique, aiming to create microfenestrations of the intima layer of the arterial wall, is a simple, elegant, and practical method to effectively treat iatrogenic intramural haematoma after stent deployment that has been associated with excellent short and midterm outcomes.

#### Conflicts of Interest

The authors declare that there is no conflict of interest regarding the publication of this paper.

#### References

- [1] B. F. Waller, ““Crackers, breakers, stretchers, drillers, scrapers, shavers, burners, welders and melters”—the future treatment of atherosclerotic coronary artery disease? A clinical-morphologic assessment,” *Journal of the American College of Cardiology*, vol. 13, no. 5, pp. 969–987, 1989.
- [2] A. Farb, R. Virmani, J. B. Atkinson, and F. D. Kolodgie, “Plaque morphology and pathologic changes in arteries from patients dying after coronary balloon angioplasty,” *Journal of the American College of Cardiology*, vol. 16, no. 6, pp. 1421–1429, 1990.
- [3] S. J. Sheris, M. R. Canos, and N. J. Weissman, “Natural history of intravascular ultrasound-detected edge dissections from coronary stent deployment,” *American Heart Journal*, vol. 139, no. 1, pp. 59–63, 2000.
- [4] G. S. Mintz, S. E. Nissen, W. D. Anderson et al., “American College of Cardiology clinical expert consensus document on standards for acquisition, measurement and reporting of intravascular ultrasound studies (IVUS). A report of the American College of Cardiology Task Force on clinical expert consensus documents,” *Journal of the American College of Cardiology*, vol. 37, no. 5, pp. 1478–1492, 2001.
- [5] A. Maehara, G. S. Mintz, A. B. Bui et al., “Incidence, morphology, angiographic findings, and outcomes of intramural hematomas after percutaneous coronary interventions: an intravascular ultrasound study,” *Circulation*, vol. 105, no. 17, pp. 2037–2042, 2002.
- [6] A. Iyisoy, M. Celik, T. Celik, and U. C. Yuksel, “The role of intravascular ultrasound guidance in the treatment of intramural hematoma probably caused by spontaneous coronary artery dissection in a young woman with acute anterior myocardial infarction,” *Cardiology Journal*, vol. 19, no. 5, pp. 532–535, 2012.
- [7] N. Taniguchi, A. Takahashi, and S. Sakamoto, “Successful fenestration using a chronic total occlusion-dedicated guide-wire in a patient with catheter-induced dissection of the right coronary artery,” *The Journal of Invasive Cardiology*, vol. 23, no. 2, pp. 84–86, 2011.
- [8] Y. Okuya, K. Fukushima, Y. Hori, T. Murayama, and N. Komiyama, “Fenestration using a scoring balloon Scoreflex® as troubleshooting for acute vessel closure due to intramural hematoma complication in percutaneous coronary intervention,” *Cardiovascular Intervention and Therapeutics*, vol. 30, no. 3, pp. 311–314, 2015.
- [9] N. Funayama, T. Konishi, T. Yamamoto, and D. Hotta, “Coronary artery hematoma treated with fenestration using a novel NSE Alpha® scoring balloon,” *Case Reports in Cardiology*, vol. 2017, Article ID 8189530, 4 pages, 2017.
- [10] H. J. Noh, J. H. Choi, Y. B. Song et al., “Intravascular ultrasound-guided troubleshooting in a large hematoma treated with fenestration using a cutting balloon,” *Korean Circulation Journal*, vol. 39, no. 4, pp. 171–174, 2009.
- [11] M. N. Vo, E. S. Brilakis, and J. A. Grantham, “Novel use of cutting balloon to treat subintimal hematomas during chronic total occlusion interventions,” *Catheterization and Cardiovascular Interventions*, vol. 91, no. 1, pp. 53–56, 2018.
- [12] B. M. McGrath and M. N. Vo, “Novel use of cutting balloon to manage compressive subintimal hematoma during left main stenting in a patient with spontaneous coronary artery dissection,” *Clinical Case Reports*, vol. 6, no. 7, pp. 1291–1295, 2018.
- [13] D. Chamié, H. G. Bezerra, G. F. Attizzani et al., “Incidence, predictors, morphological characteristics, and clinical outcomes of stent edge dissections detected by optical coherence tomography,” *JACC: Cardiovascular Interventions*, vol. 6, no. 8, pp. 800–813, 2013.
- [14] W. Liu, Y. J. Zhou, Y. Y. Liu, and D. M. Shi, “Is this spontaneous coronary intramural hematoma or fibrotic plaque?,” *JACC: Cardiovascular Interventions*, vol. 6, no. 9, pp. 983–984, 2013.